



Penile chancre, shaft

Source: Dr. John Toney, Southeast STD/HIV Prevention Training Center

5



DEPARTMENT OF HEALTH AND HUMAN SERVICES
Centers for Disease Control Prevention
Atlanta, Georgia, 30333





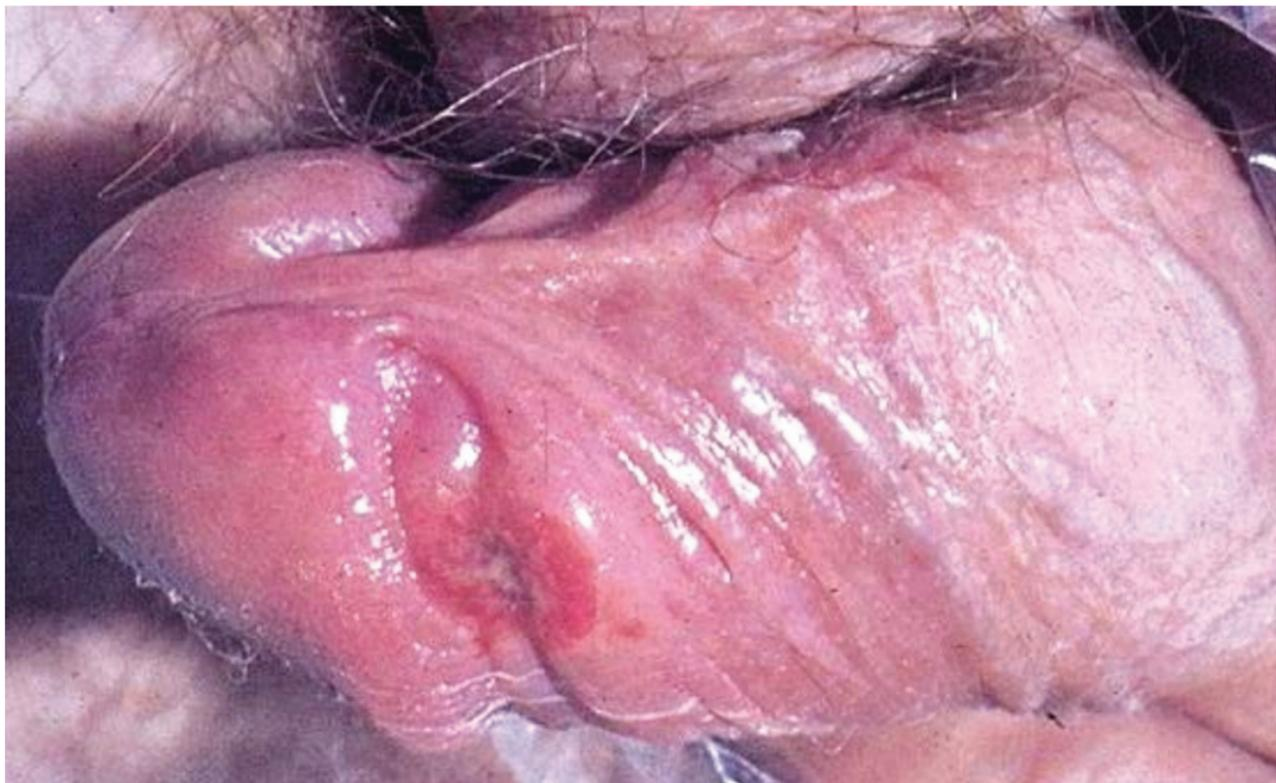

Penile chancre, underside of glans

Source: Public Health Agency of Canada

6



DEPARTMENT OF HEALTH AND HUMAN SERVICES
Centers for Disease Control and Prevention
Atlanta, Georgia, 30333





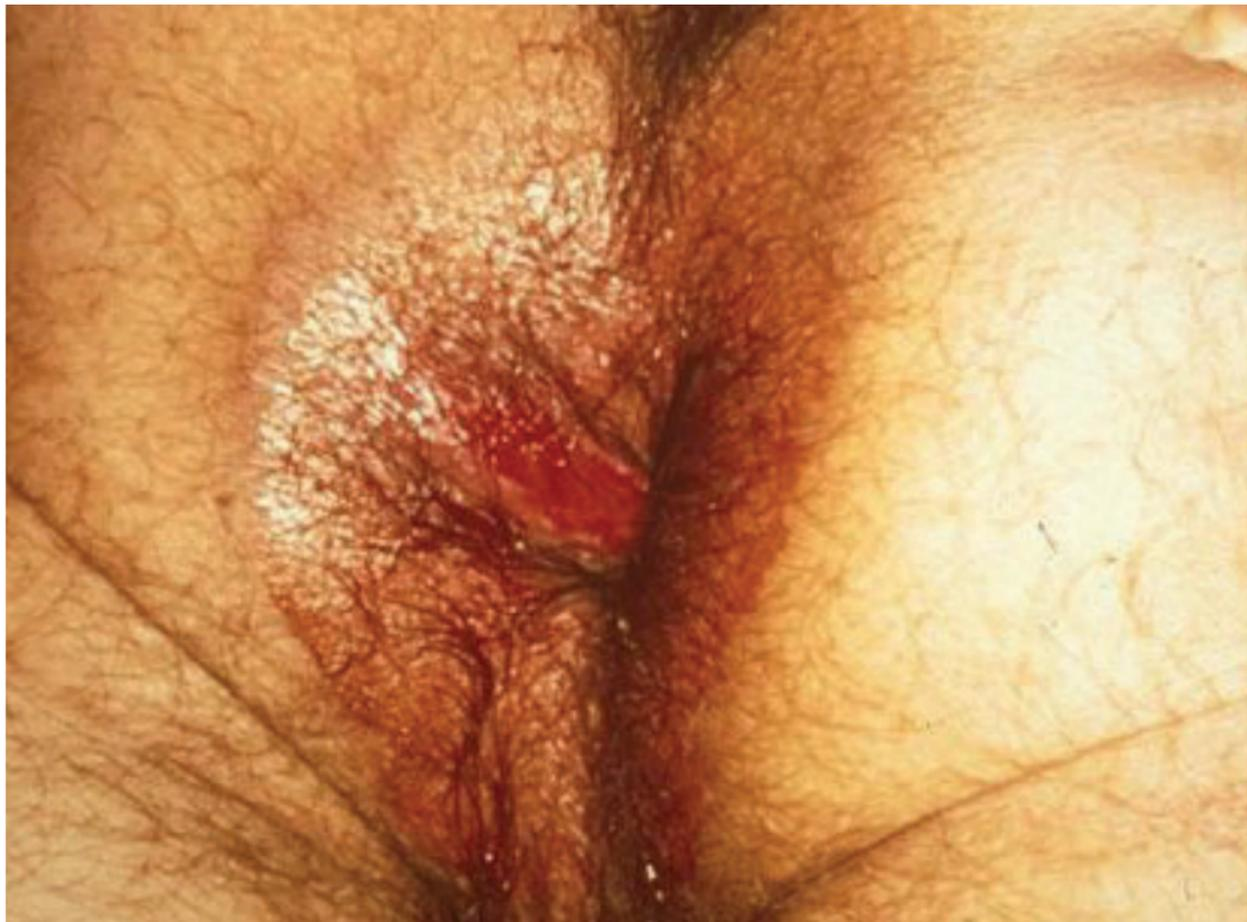

Perianal chancre

Source: Negusse Ocbamichael, Seattle STD/HIV Prevention Training Center

7



DEPARTMENT OF HEALTH AND HUMAN SERVICES
Centers for Disease Control Prevention
Atlanta, Georgia, 30333





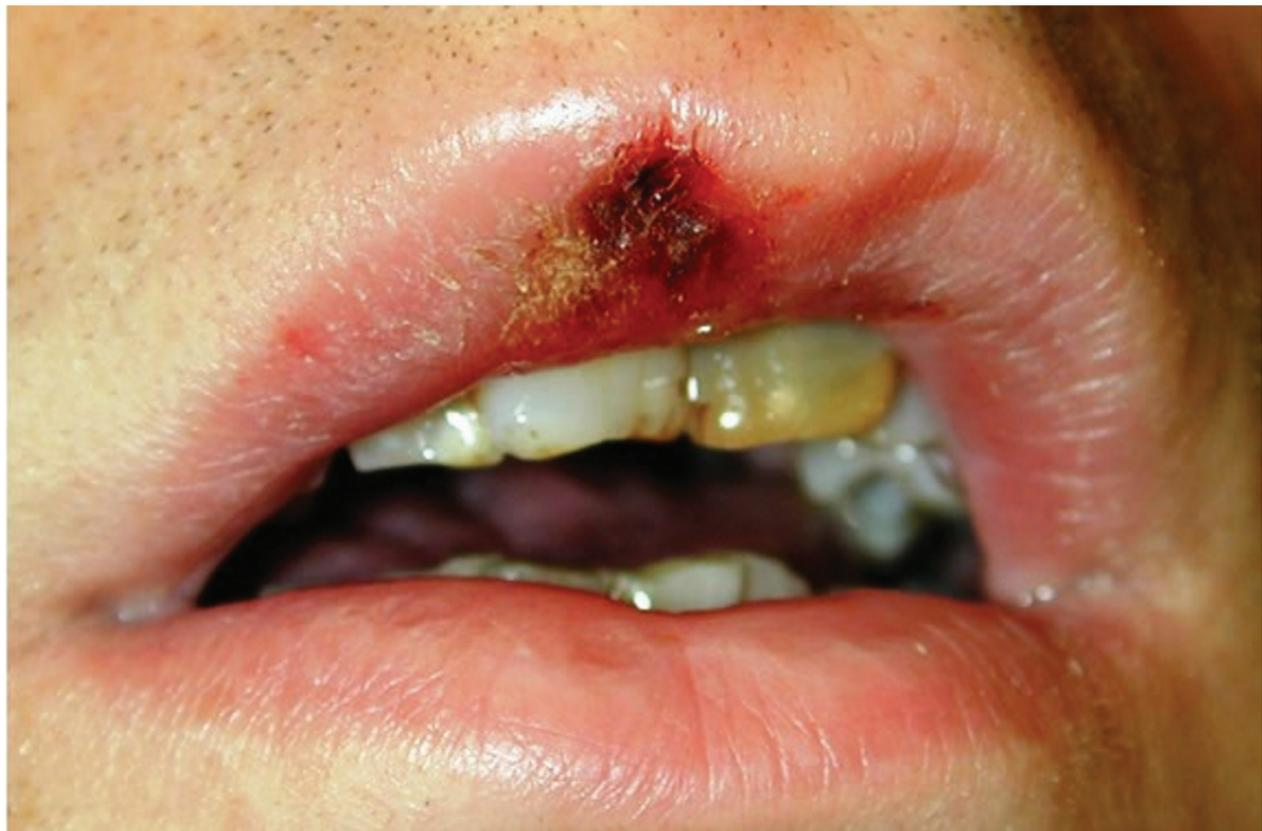

Oral chancre, upper lip
Source: Public Health Agency of Canada

8



DEPARTMENT OF HEALTH AND HUMAN SERVICES
Centers for Disease Control Prevention
Atlanta, Georgia, 30333





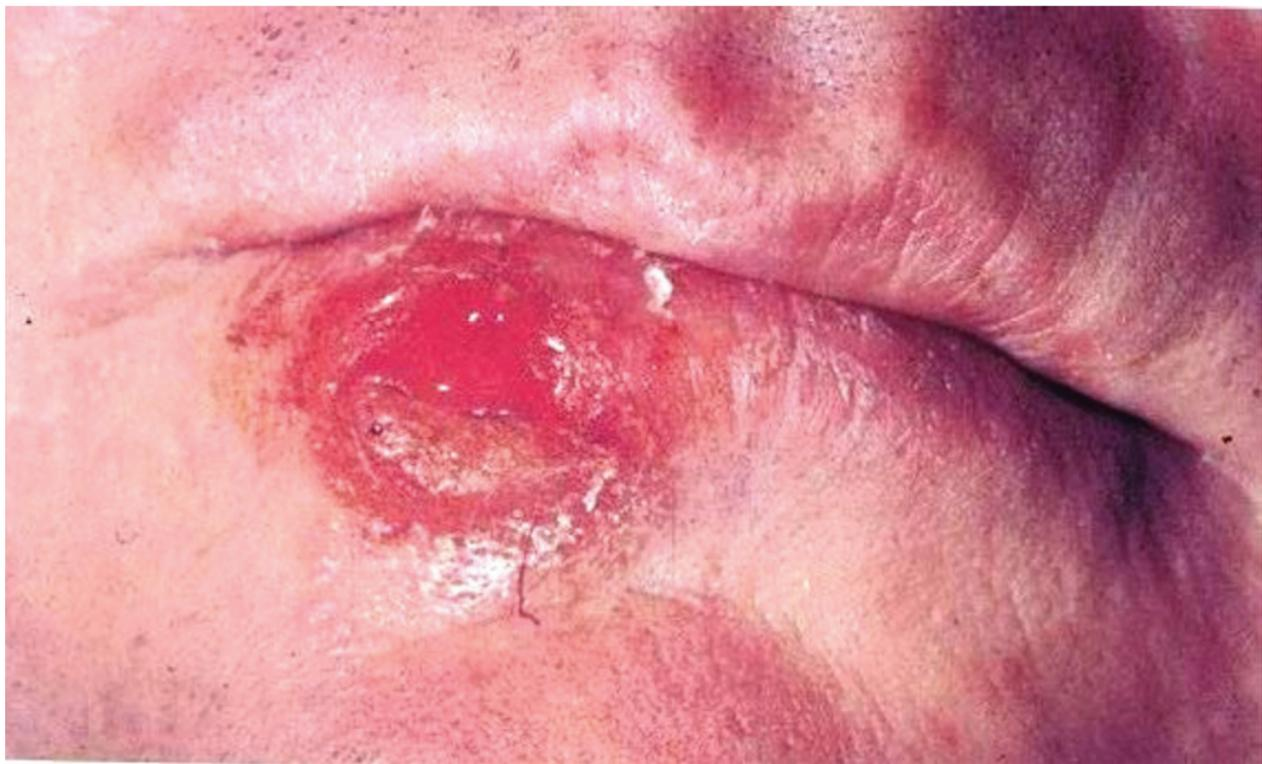

Oral chancre, lower lip
Source: Public Health Agency of Canada

9



DEPARTMENT OF HEALTH AND HUMAN SERVICES
Centers for Disease Control Prevention
Atlanta, Georgia, 30333





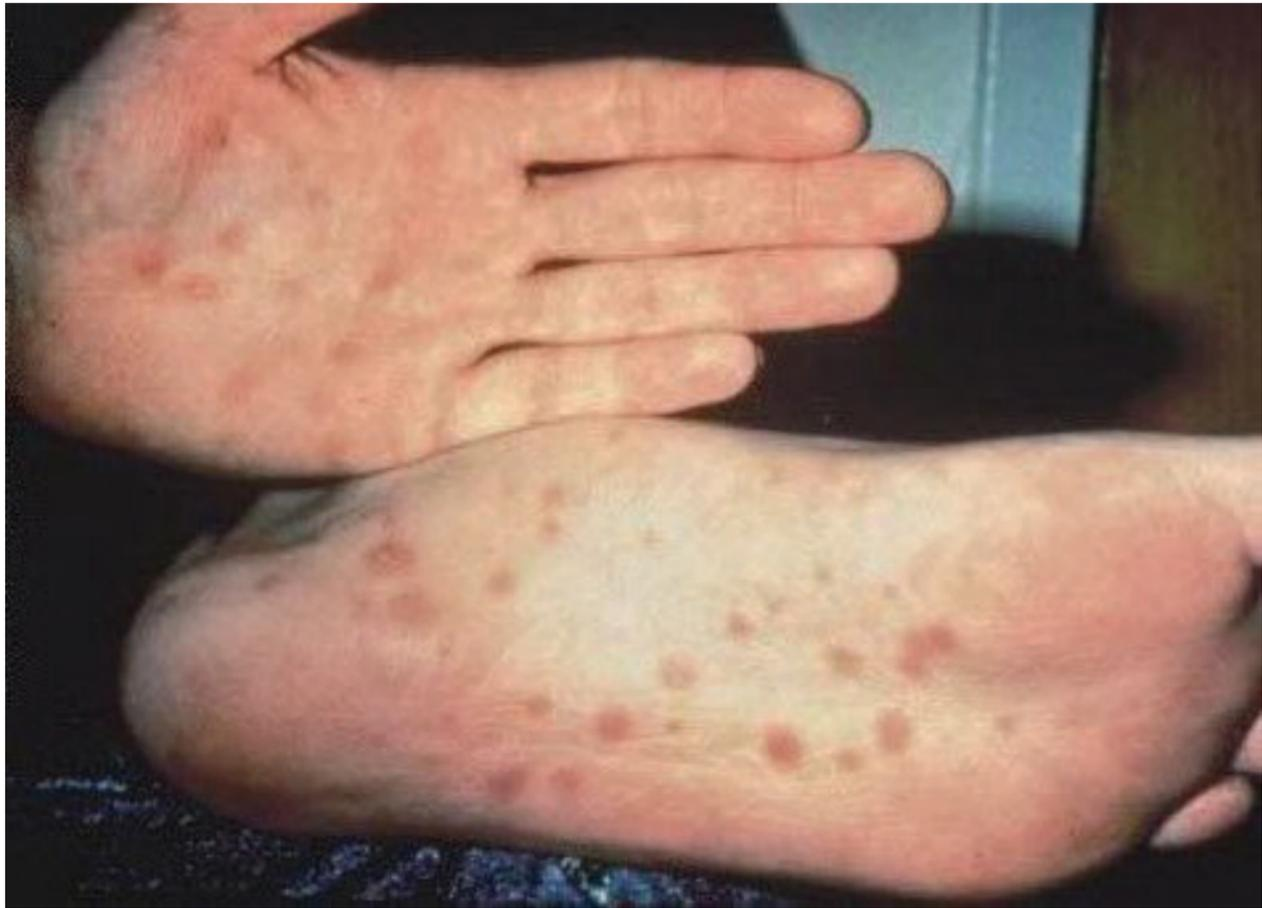

Palmar and plantar rash

Source: Connie Celum, Walter Stamm, Seattle STD/HIV Prevention Training Center

10



DEPARTMENT OF HEALTH AND HUMAN SERVICES
Centers for Disease Control and Prevention
Atlanta, Georgia, 30333





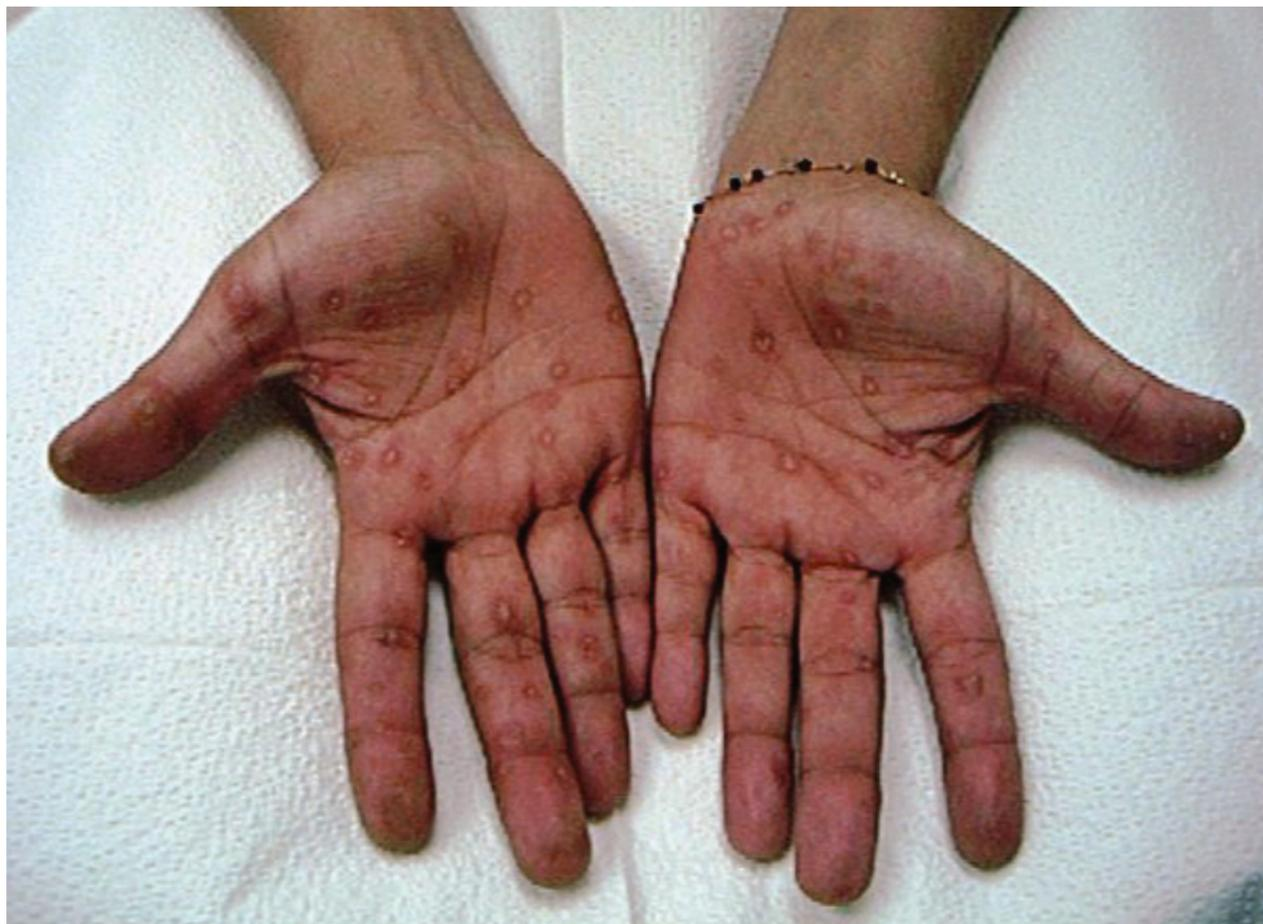

Palmar rash

Source: Dr. John Toney, Southeast STD/HIV Prevention Training Center

12



DEPARTMENT OF HEALTH AND HUMAN SERVICES
Centers for Disease Control and Prevention
Atlanta, Georgia, 30333





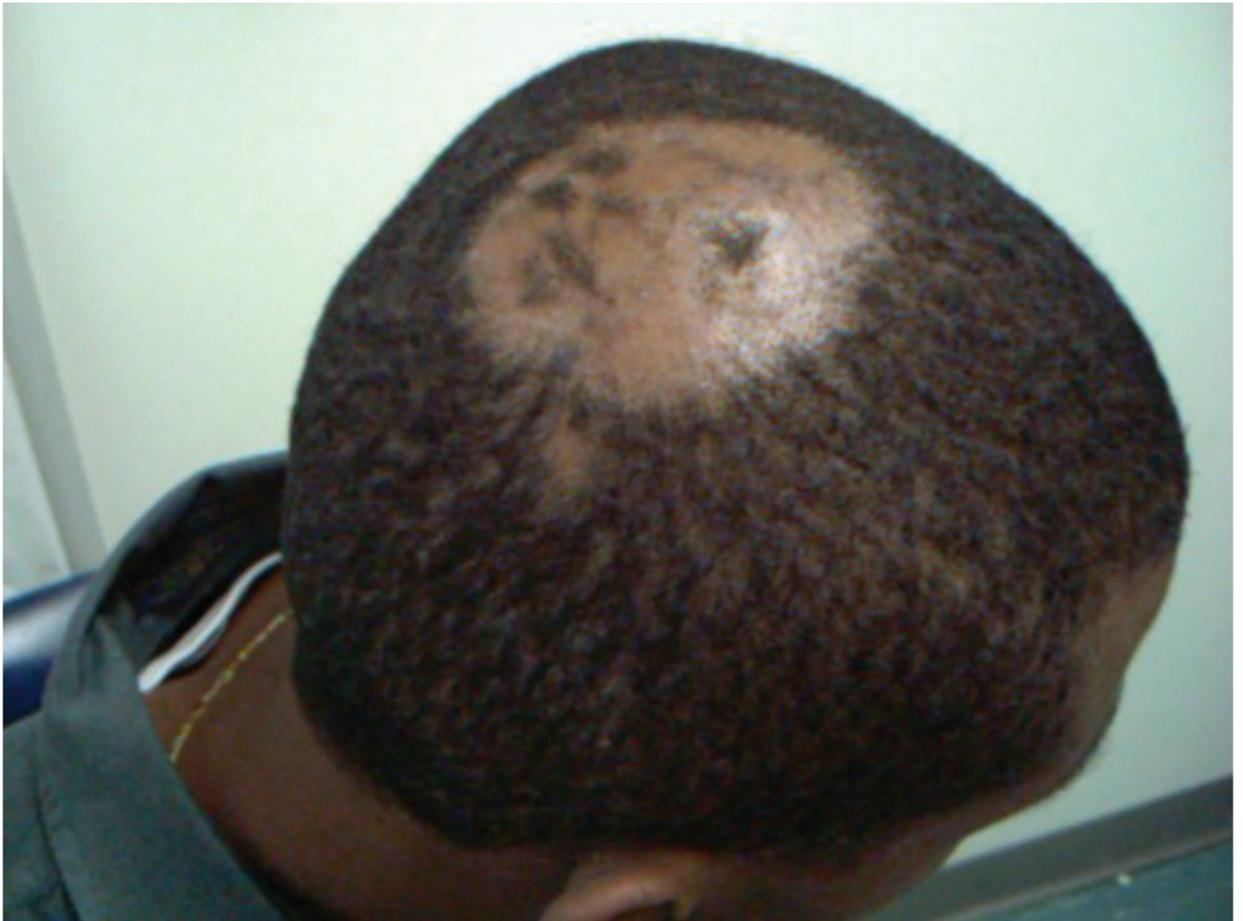

Alopecia (1)

Source: Dr. John Toney, Southeast STD/HIV Prevention Training Center

13



DEPARTMENT OF HEALTH AND HUMAN SERVICES
Centers for Disease Control Prevention
Atlanta, Georgia, 30333





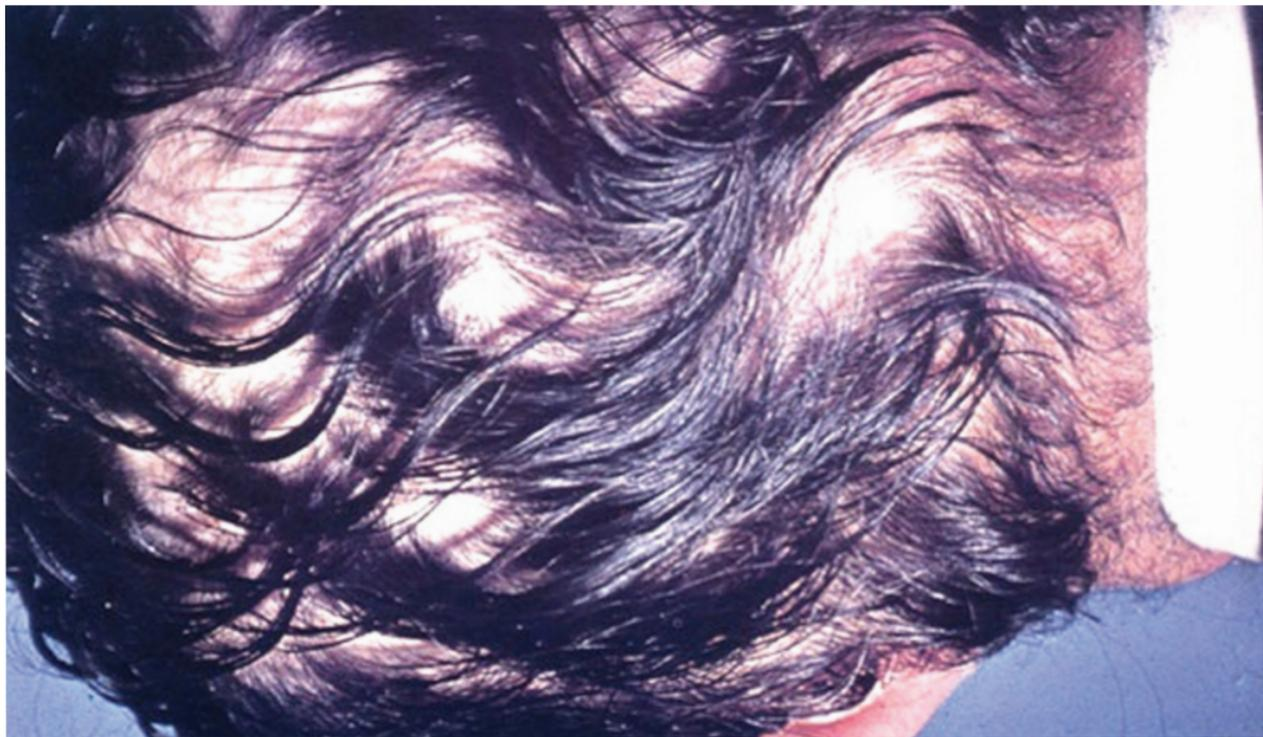

Alopecia (2)

Source: Public Health Agency of Canada

14



DEPARTMENT OF HEALTH AND HUMAN SERVICES
Centers for Disease Control and Prevention
Atlanta, Georgia, 30333





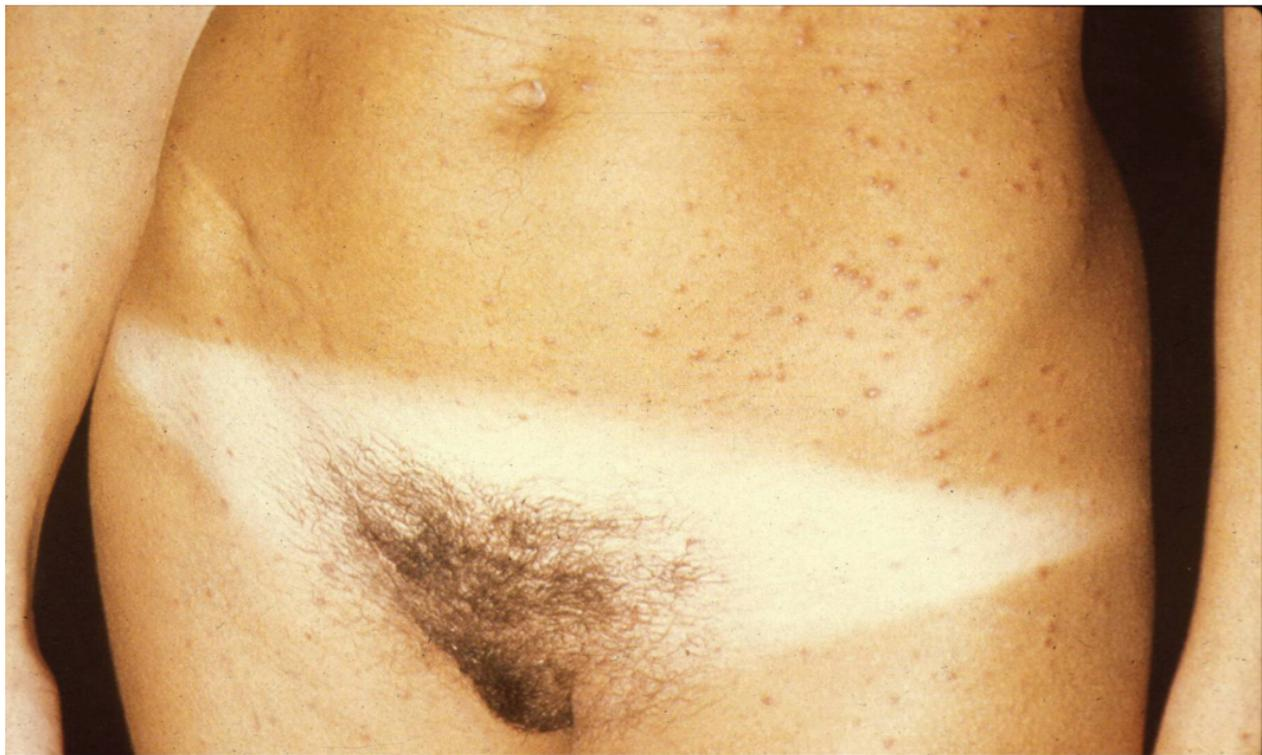

Generalized body rash

Source: Seattle STD/HIV Prevention Training Center

15



DEPARTMENT OF HEALTH AND HUMAN SERVICES
Centers for Disease Control Prevention
Atlanta, Georgia, 30333





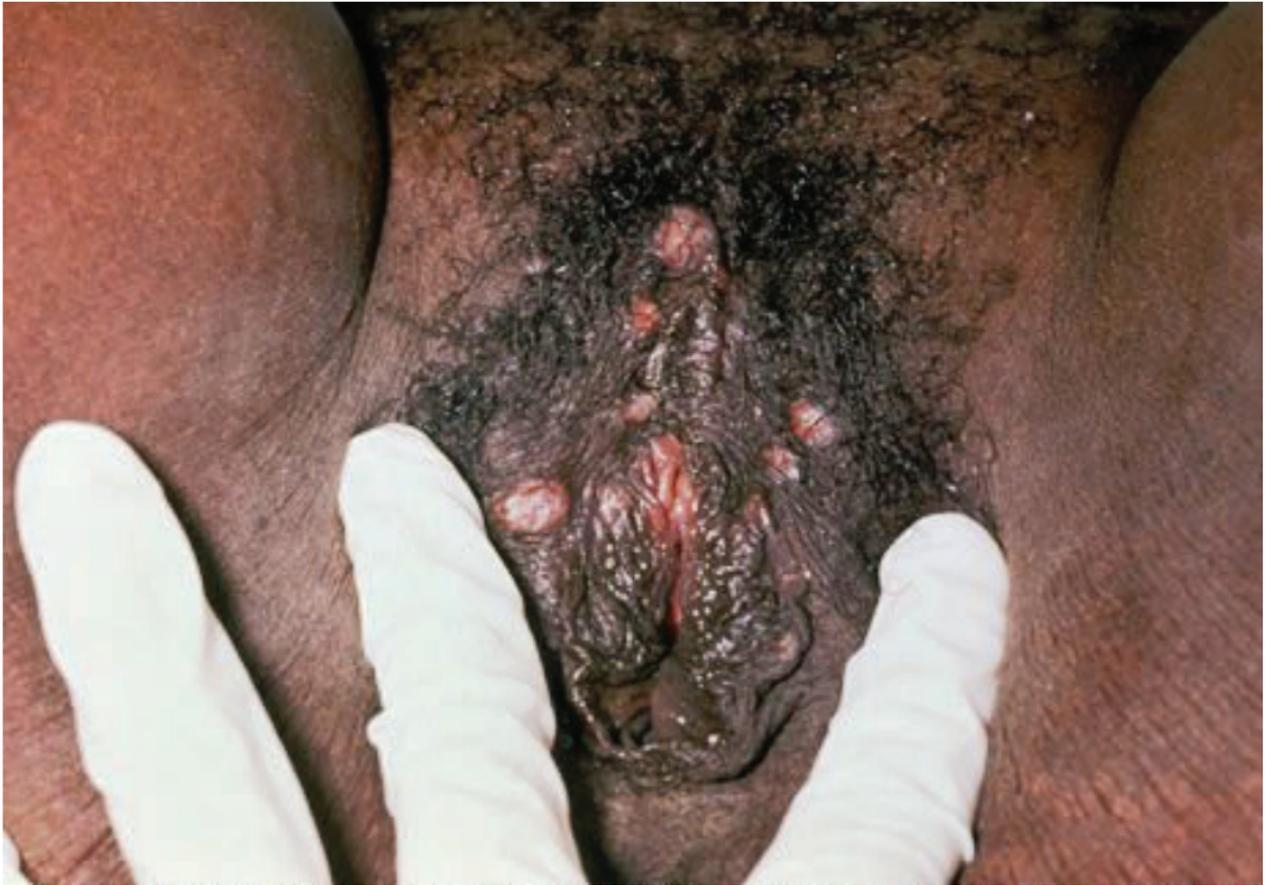

Condylomata lata, labia

Source: Connie Celum, Walter Stamm, Seattle STD/HIV Prevention Training Center

16



DEPARTMENT OF HEALTH AND HUMAN SERVICES
Centers for Disease Control and Prevention
Atlanta, Georgia, 30333





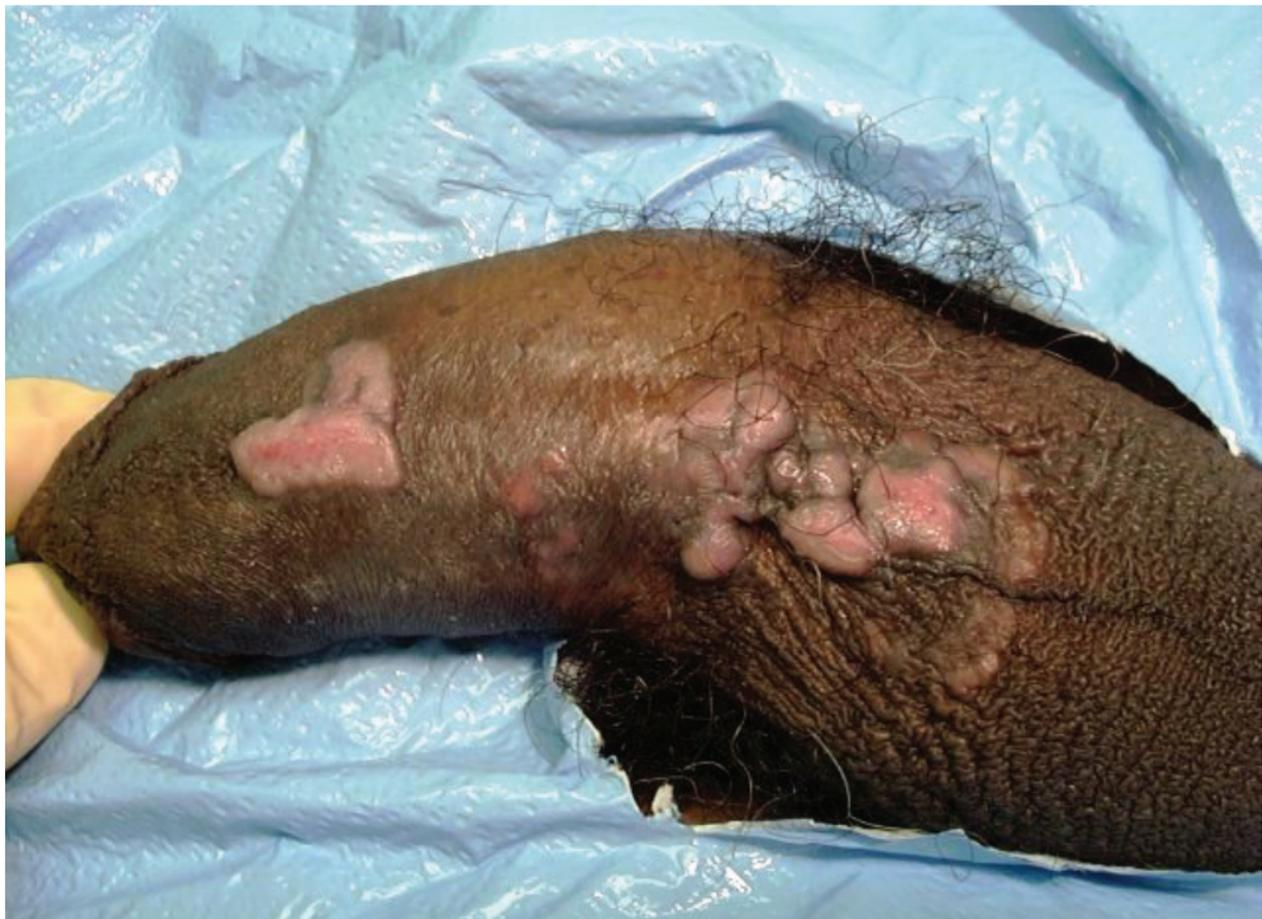

Condylomata lata, penis

Source: Dr. John Toney, Southeast STD/HIV Prevention Training Center

17



DEPARTMENT OF HEALTH AND HUMAN SERVICES
Centers for Disease Control Prevention
Atlanta, Georgia, 30333





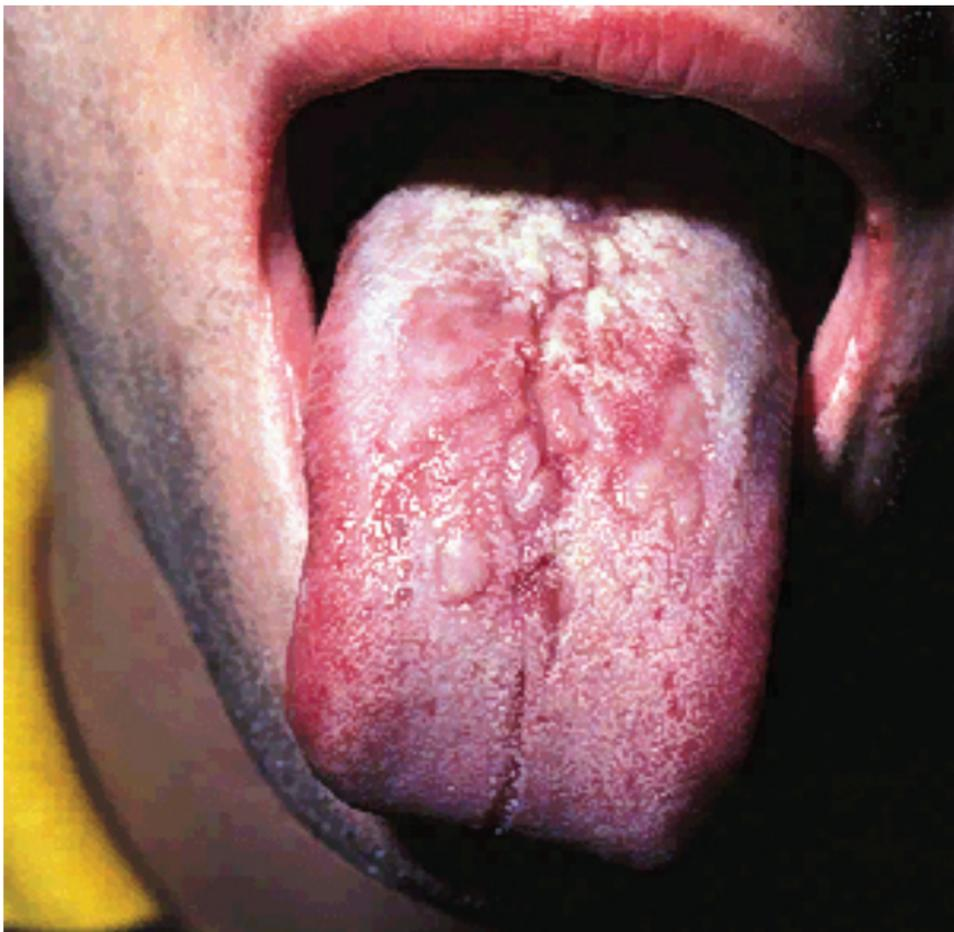

Mucous patches, oral

Source: Seattle STD/HIV Prevention Training Center

18



DEPARTMENT OF HEALTH AND HUMAN SERVICES
Centers for Disease Control and Prevention
Atlanta, Georgia, 30333





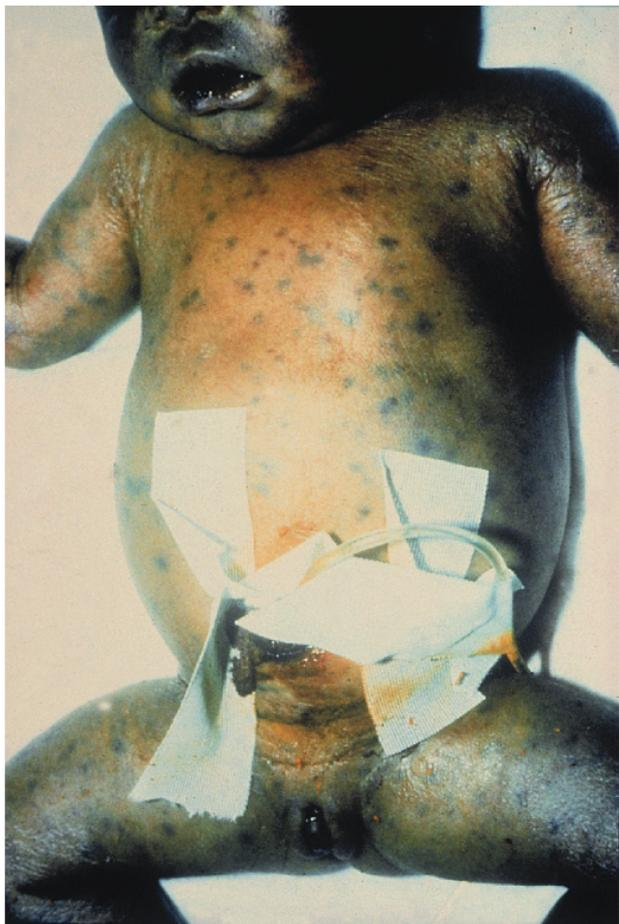

Congenital syphilis exhibiting classic skin rash

Source: Ron Ballard, Centers for Disease Control and Prevention,
Division of STD Prevention

19



DEPARTMENT OF HEALTH AND HUMAN SERVICES
Centers for Disease Control Prevention
Atlanta, Georgia, 30333

